## Injury group: Primary teeth



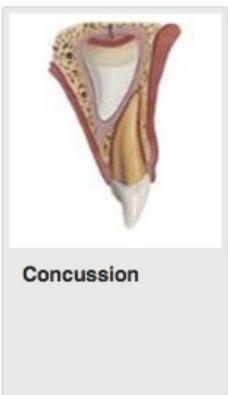

Concussion



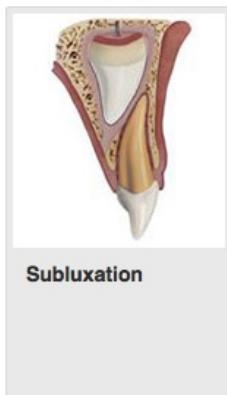

Subluxation



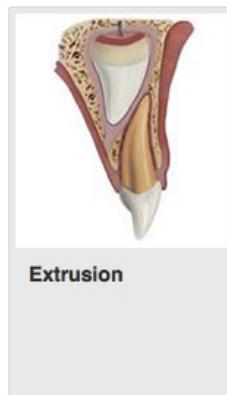

Extrusion



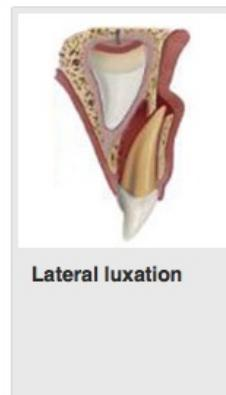

Lateral luxation



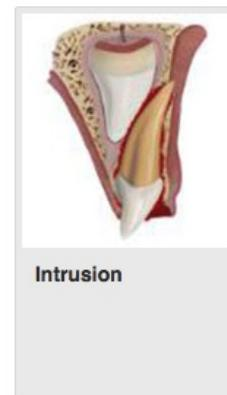

Intrusion



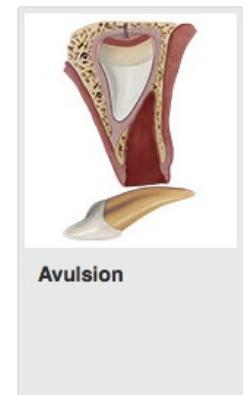

Avulsion



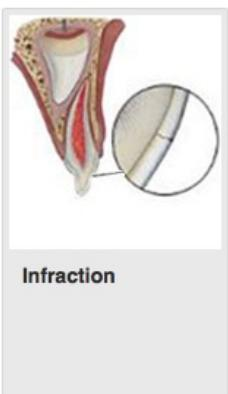

Infraction



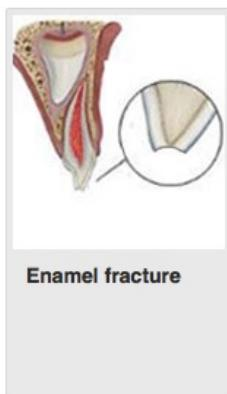

Enamel fracture



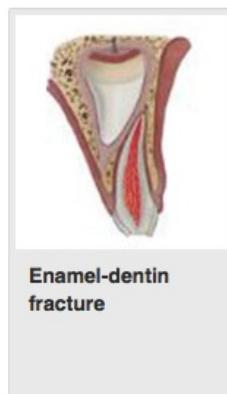

Enamel-dentin  
fracture



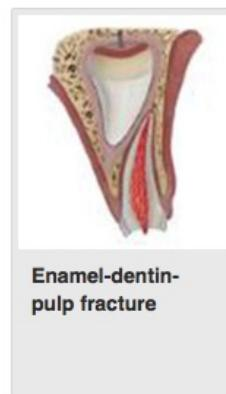

Enamel-dentin-  
pulp fracture



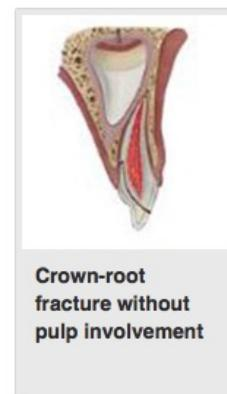

Crown-root  
fracture without  
pulp involvement



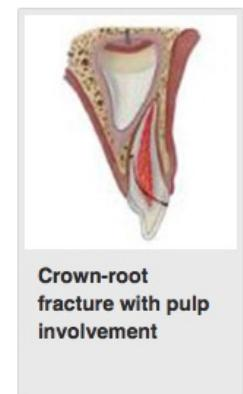

Crown-root  
fracture with pulp  
involvement



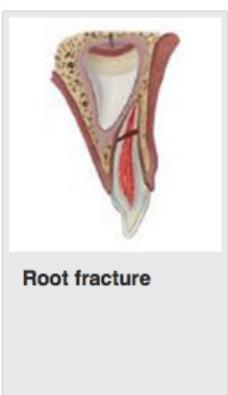

Root fracture



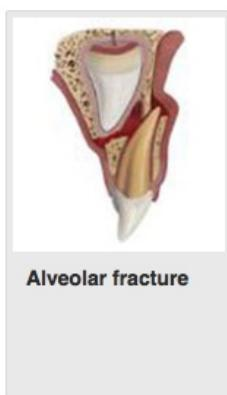

Alveolar fracture